

# APPLY YOUR KNOWLEDGE

## Body System Review

For each of the following pictures, label the appropriate lines with the name of the part of the body system being shown. Use the list of words that correspond with each picture to help in your labeling. Try not to use the textbook unless you have difficulty.

### The Nervous System

- Brain
- Cervical plexus
- Spinal cord
- Thoracic intercostal nerves
- Pudendal
- Femoral nerve
- Brachial plexus
- Ilioinguinal nerve
- Greater splanchnic nerve
- Iliohypogastric nerve
- Inferior hypogastric nerve
- Genital branch of the genitofemoral nerve
- Sciatic nerve
- Vertebral column



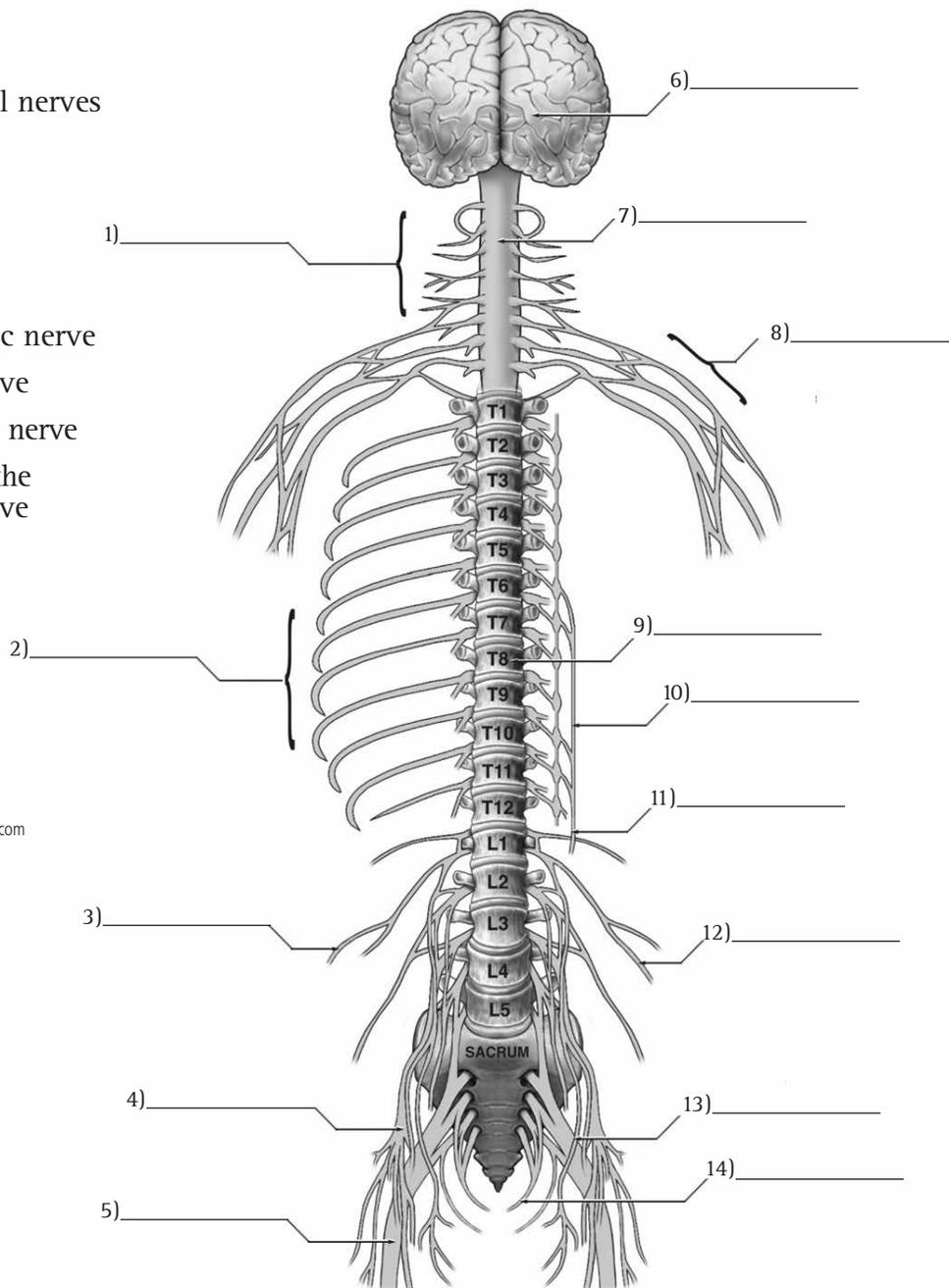

Medical Illustration Copyright  
 ©2008 Nucleus Medical Media,  
 All rights reserved. www.nucleusinc.com