Pelvic Girdle

- Sacroiliac joint
- Coccyx
- Pubic symphysis
- 5th Lumbar
- Ischial tuberosity
- Ilium
- Acetabulum
- Ischium
- Sacral foramen
- Sacrum
- Iliac crest
- Pubis



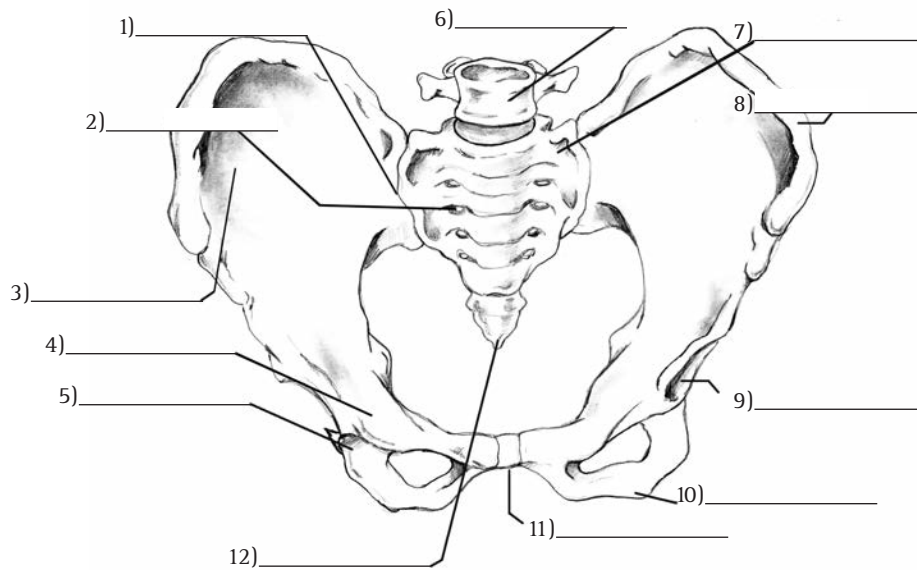

Lower Extremity

- Phalanges
- Calcaneus
- Fibula
- Metatarsals
- Tibia
- Talus
- Tarsals
- Lateral Malleolus



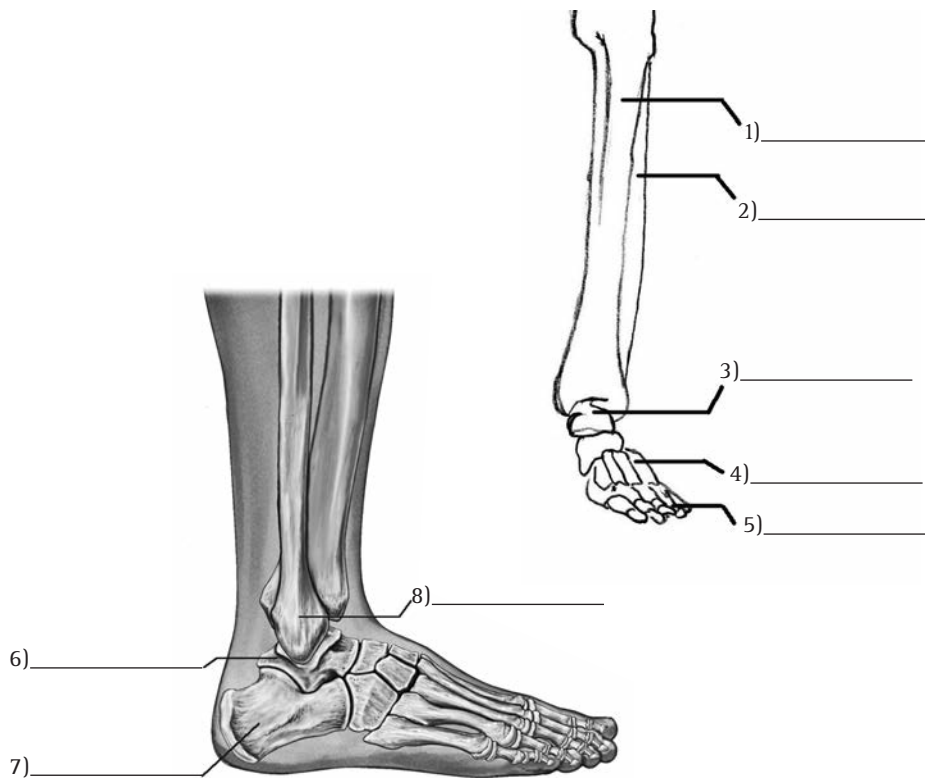

Medical Illustration Copyright ©2009 Nucleus Medical Media,
All rights reserved. www.nucleusinc.com